EXTENSÃO PROXIMAL DE TROMBOSE AÓRTICA JUXTARENAL: UMA COMPLICAÇÃO SUBESTIMADA?

PROXIMAL EXTENSION OF JUXTA-RENAL AORTIC THROMBOSIS: AN UNDERESTIMATED COMPLICATION?

Mickael Henriques¹, Augusto Ministro^{1,2,3}, Emanuel Silva¹, Vanda Pinto¹, João Rato¹, Luís Mendes Pedro^{1,2,3}

1. Serviço de Angiologia e Cirurgia Vascular, Centro Hospitalar e Universitário Lisboa Norte, E.P.E.

2. Faculdade de Medicina da Universidade de Lisboa

3. Centro Académico de Medicina de Lisboa

Recebido a 01 de setembro de 2020 Aceite a 29 de dezembro de 2020

RESUMO

A trombose aórtica justa-renal pode complicar-se pela extensão proximal do trombo para a placa visceral.

Neste artigo, apresentamos o caso clínico de um doente com queixas de claudicação intermitente incapacitante causada por trombose aórtica justa-renal com progressão proximal do trombo à região visceral e oclusão da artéria renal esquerda, embora mantendo a funcionalidade do rim através da circulação colateral. Este achado imagiológico implicou a alteração da estratégia cirúrgica habitual com necessidade de rotação visceral medial e clampagem aórtica supracelíaca. Concomitantemente, optou-se por revascularizar a artéria renal esquerda, enquanto se perfundia a artéria renal direita com lactato de Ringer. A cirurgia e o período pós-operatório decorreram sem complicações.

A progressão visceral da trombose aórtica justa-renal é um evento pouco frequente, em 3 a 15% dos casos, mas que obriga a alterações na abordagem cirúrgica, com necessidade de clampagem proximal da aorta abdominal e ao uso de estratégias adjuvantes para minimizar as consequências da hipoperfusão renal e visceral.

Palavras-chave

Doença oclusiva aorto-ilíaca; justa-renal; doença arterial renal; revascularização.

ABSTRACT

Aorto-iliac occlusive disease sometimes extends proximally with involvement of the renal arteries and visceral aorta, with loss of renal functional mass and intestinal ischemia.

In this article we report the case of a patient presenting with progressive disabling intermittent claudication caused by chronic juxtarenal aortic thrombosis with proximal progression and involvement of the left renal artery, with a functional kidney preserved by the collateral circulation. This imagiologic finding led to a change in the usual surgical procedure, needing a supraceliac aortic clamp. Simultaneously, we choose to revascularize the left renal artery while perfunding the right renal artery with cold Ringer's lactate solution during clamping period. No complications occurred during the surgery and post-operative period.

Renal involvement in aortic juxtarenal thrombosis occurs in 3 to 15% of the cases but demands a more complex surgical approach with more proximal aortic clamping level as well as the use of intraoperative strategies to protect the visceral and renal territories.

Keywords

Aorto-iliac occlusive disease; juxta-renal; arterial renal disease; revascularization.

^{*}Autor para correspondência.

Correio eletrónico: mikhenriq@gmail.com (M. Henriques).

INTRODUCTION/OBJECTIVES

Aorto-iliac occlusive disease (AIOD) usually develops at the aortic bifurcation and may be associated to proximal and distal progression, leading to complete aortic thrombosis in 3-15% of the cases.⁽¹⁻⁶⁾

Due to the development of collateral circulation, symptoms may be mild and well tolerated and patients presenting with intermittent claudication do not usually progress to chronic limb threatening ischemia.

However, the thrombus may extend proximally to the renal arteries and visceral aorta, leading to deterioration of the renal function and developing or worsening of severe arterial hypertension.

We report the uncommon case of a patient with a ortic thrombosis associated to occlusion of the left renal artery.

CASE REPORT

The following case is reported after informed consent was given by the patient.

A 56-year-old man, heavy smoker and with no other risk factors for atherosclerosis, presented in 2018 at the outpatient clinic with disabling intermittent proximal claudication, grade I and category 3 in the Rutherford classification, and absent femoral pulses. There were no complaints of sexual disfunction. Aspirin, sinvastatin and cilostazol were prescribed, regular physical activity and smoking cessation were encouraged.

The color-flow duplex scan showed the presence of severe aorto-iliac occlusive disease, direct signs of infra-renal aortic occlusion and monophasic wave patterns in both femoral arteries. There was no evidence of femoro-popliteal or tibio-peroneal occlusive disease.

A CT-angio was requested and revealed juxtarenal aortic thrombosis without the involvement of the renal arteries (Figure 1), extending through the common and proximal external iliac arteries with heavily calcified walls. The femoro-popliteal and tibio-peroneal sectors did not present significant occlusive disease.

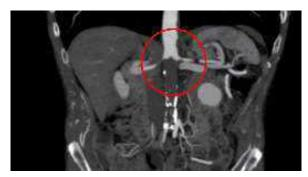

Figure 1 Coronal view of the pararenal aorta showing juxtarenal aortic thrombosis, with patent renal arteries (2018).

The patient was proposed for an aortic thrombectomy and aorto-bifemoral interposition graft and was included in a surgical waiting list with low priority due to the chronic claudication status.

During the waiting period the symptoms remained stable but with little improvement despite the given medication. In 2020, the patient was summoned for surgery.

The general medical assessment was normal, with no cardiac, pulmonary, renal or metabolic impairment. A new CT-angio was performed and showed the proximal extension of the thrombus (Figure 2A), with occlusion of the left renal artery (LRA) and delayed perfusion of the left kidney, which measured 7cm (bipolar diameter) (Figure 2B). There was also a layer of thrombus in the lateral aspect of the aorta extending to the celiac trunk level (Figure 2A).

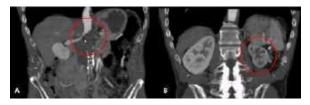

Figure 2 A. Coronal view of the pararenal aorta showing juxtarenal aortic thrombosis involving the LRA (2020). **B.** Coronal view of the left kidney showing the presence of contrast perfusion despite main artery occlusion.

With these new findings, the surgical strategy changed, and the patient was proposed for a medial visceral rotation approach. The access to the whole aorta, from the supraceliac level to the bifurcation, was obtained through a paramedian Risberg incision with medial visceral rotation followed by tunneling to the femoral arteries.

After systemic heparinization (2000 units), supraceliac aortic clamping was performed followed by longitudinal aortotomy which allowed the visualization of the ostia of the celiac trunk (CT), superior mesenteric artery (SMA) and right renal artery (RRA). After proper thromboendarterectomy of the para-visceral aorta, the RRA was cannulated and perfused with cold Ringer's lactate solution. The proximal end-to-end anastomosis was then performed and including the CT, SMA and RRA ostia.

The supraceliac clamping time was 23 minutes and the patient resumed diuresis after 4 minutes.

We also decided to revascularize the left kidney taking into account that the distal left renal artery was patent, there was late kidney perfusion on the CT-angio and the bipolar diameter was 7cm. This artery was managed by eversion endarterectomy and implantation on the bifurcated graft (Dacron 16x8mm, Jotec[®], Figure 3).





Figure 3 Schematic view of the proximal anastomosis involving the CT, SMA and RRA and reimplantation of the LRA in the graft.

Distally, the graft was an astomosed to the common femoral arteries.

The surgical time was 270 minutes, blood loss was estimated around 1000mL and two red blood cell packs were transfused. Additionally, 4500mL of polyelectrolytic solution were infused with a total intraoperative diuresis of 1600mL. The post-operative period was uneventful, the lower limb pulses recovered normally, and the patient was discharged at day 5 post-intervention. After two months, the patient presented no claudication symptoms, maintained femoral pulses, normal blood pressure values and no significant changes in serum creatinine levels (Table 1).

The control CT-angio showed the integrity of all anastomoses and the patency of the four visceral vessels (Figure 4A). There was also improvement in contrast captation by the left kidney (Figure 4B).

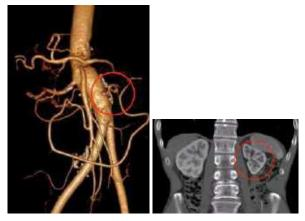

Figure 4 A. Coronal view of the pararenal aorta showing patency of the reimplanted left renal artery. **B.** Coronal view of the left kidney showing improved contrast perfusion after revascularization

Table 1 Evolution of hemoglobin, serum creatinine and blood pressure values through time, before LRA occlusion (2018),before and after intervention. NA - Non available

	2018	Day before inter- vention (admission)	Day 5 post-inter- vention (discharge)	2 months post-intervention
Hemoglobin (g/dL)	NA	13,5	8,8	12,9
Creatinine (mg/dL)	NA	1,14	1,17	1,21
Blood pressure (systolic/ diastolic, mmHg)	128/75	131/78	137/83	134/86

DISCUSSION/CONCLUSIONS

We presented a case of juxtarenal aortic thrombosis that progressed to the supra-renal level and led to renal occlusion in a 2-year period. This uncommon complication was assessed by the study of Starret in 1974⁽²⁾ which found that it may occur in one third of the cases throughout a period of 5 to 10 years. However, more recent studies did not confirm these findings and found this complication to be more uncommon than previously thought. The involvement of the renal arteries seems to have an estimated prevalence of 3–15%.⁽³⁻⁶⁾

Due to the risk of loss of renal mass and even intestinal ischemia, the treatment of patients with juxtarenal aortic

thrombosis should be considered.

Another consequence of thrombus progression to the celiac level is the need to change the surgical approach to a more difficult procedure with supraceliac clamping and associated to higher potential of complications.

In this case, we decided to revascularize the lower limbs due to the disabling symptoms and we chose a conventional approach due to the young age and good physiological reserve of the patient.

Regarding the decision for LRA revascularization, we should keep in mind that in some cases of occlusion of the main renal artery the pericapsular circulation may preserve the kidney through the adrenal and lumbar arteries^(7,) allowing the revascularization of a viable kidney.^(6,9) Our criteria to proceed to revascularization of an occluded renal artery are the distal patency of the artery, the renal bipolar diameter >7cm^(8,9) and the late contrast perfusion in the CT-angio. While there is an ample discussion regarding medical treatment or renal revascularization in a therosclerotic renal artery disease, with several randomized controlled trials reporting no significant advantage of stenting⁽¹⁰⁻¹²⁾, there are specific clinical settings where revascularization, endovascular or surgical, are clearly indicated and that were not considered in the above trials. Studies from the 1990's showed the long-term functional benefit of revascularization in selected patients with renal occlusion⁽¹³⁾, also in patients submitted to thoracoabdominal or suprarenal aneurysm repair.(14-17) When there is a need to clamp the supraceliac aorta, the use of adjuvant techniques to protect the kidneys is beneficial. Solutions like cold Ringer's lactate⁽¹⁷⁻¹⁹⁾ and more recently custodiol⁽²⁰⁾ are established strategies to decrease the risk of postoperative renal failure, streadily available in our center with a simple perfusion technique (IV bag, tube and Pruitt irrigation catheter).

In conclusion, the progression of juxtarenal aortic thrombosis to the supra-renal level is uncommon, associated to loss of renal mass and may implicate more challenging surgical procedures. When a surgical indication is considered, these patients, should not wait for long periods of time.

REFERENCES

- 1. Imparato, A. M., Kim, G. E., Davidson, T., Crowley, J. G. (1975). Intermittent claudication: its natural course. *Surgery*, 78(6), 795-799.
- Starrett, R. W., & Stoney, R. J. (1974). Juxtarenal aortic occlusion. Surgery, 76(6), 890-897.
- Madiba, T. E., & Robbs, J. V. (1993). Aortofemoral bypass in the presence of total juxtarenal aortic occlusion. European Journal of Vascular and Endovascular Surgery, 7(1), 77-81.
- Reilly, L. M., Sauer, L., Weinstein, E. S., Ehrenfeld, W. K., Goldstone, J., Stoney, R. J. (1990). Infrarenal aortic occlusion: does it threaten renal perfusion or function?. *Journal of Vascular Surgery*, 11(2), 216-225.
- Erskine, J. M., Gerbode, F. L., French, S. 3., & Hood, R. M. (1959). Surgical Treatment of Thrombotic Occlusion of Aorta and Iliac Arteries: The Leriche Syndrome. *AMA archives of surgery*, 79(1), 85-93.
- 6. Rob, C. G. (1960). Chronic occlusive disease of the aorta and iliac arteries (treatment and results). *J. Cardiovasc. Surg.*, 1, 57.
- Yune, H. Y., Klatte, E. C. (1976). Collateral circulation to an ischemic kidney. *Radiology*, 119(3), 539-546.
- a Gama, A. D., Nunes, J. S., & Pedro, L. M. (2003). Revascularization surgery of an anuric solitary kidney using the left colic artery as a free graft. *Revista portuguesa de cirurgia cardio-toracica e vascular: orgao oficial da Sociedade Portuguesa de Cirurgia*

Cardio-Toracica e Vascular, 10(3), 141.

- 9. Hirsch, A. T., Haskal, Z. J., Hertzer, N. R., Bakal, C. W., Creager, M. A., Halperin, J. L., Rosenfield, K. A. (2006). ACC/AHA 2005 practice guidelines for the management of patients with peripheral arterial disease (lower extremity, renal, mesenteric, and abdominal aortic) a collaborative report from the American Association for Vascular Surgery/Society for Vascular Surgery,* Society for Cardiovascular Angiography and Interventional Radiology, and the ACC/AHA Task Force on Practice Guidelines. *Circulation*, 113(11), e463-e654.
- Bax, L., Woittiez, A. J. J., Kouwenberg, H. J., Mali, W. P., Buskens, E., Beek, F. J., et al. (2009). Stent placement in patients with atherosclerotic renal artery stenosis and impaired renal function: a randomized trial. *Annals of internal medicine*, 150(12), 840-848.
- Wheatley K, Ives N, Gray R, Kalra PA, Moss JG, Baigent C, et al. (2009). Revascularization versus medical therapy for renal-artery stenosis. New England Journal of Medicine, 361(20), 1953-1962.
- 12. Bavry, A. A., Kapadia, S. R., Bhatt, D. L., Kumbhani, D. J. (2014). Renal artery revascularization: updated meta-analysis with the CORAL trial. *JAMA internal medicine*, 174(11), 1849-1851.
- Dean, R. H., Englund, R., Dupont, W. D., Meacham, P. W., Plummer, W. D., Jr, Pierce, R., Ezell, C. (1985). Retrieval of renal function by revascularization. Study of preoperative outcome predictors. *Annals of surgery*, 202(3), 367-375.
- Svensson, L. G., Crawford, E. S., Hess, K. R., Coselli, J. S., & Safi, H. J. (1992). Thoracoabdominal aortic aneurysms associated with celiac, superior mesenteric, and renal artery occlusive disease: methods and analysis of results in 271 patients. *Journal of Vascular Surgery*, 16(3), 378-390.
- Allen, B. T., Anderson, C. B., Rubin, B. G., Flye, M. W., Baumann, D. S., Sicard, G. A. (1993). Preservation of renal function in juxtarenal and suprarenal abdominal aortic aneurysm repair. *Journal of Vascular Surgery*, 17(5), 948-959.
- Svensson, L. G., Coselli, J. S., Safi, H. J., Hess, K. R., & Crawford, E. S. (1989). Appraisal of adjuncts to prevent acute renal failure after surgery on the thoracic or thoracoabdominal aorta. *Journal of Vascular Surgery*, 10(3), 230-239.
- 17. Coselli, J. S. (2010). Strategies for renal and visceral protection in thoracoabdominal aortic surgery. In https://core.ac.uk/download/ pdf/82041469.pdf accessed in 31 August 2020.
- Crutchley, T. A., Pearce, J. D., Craven, T. E., Edwards, M. S., Dean, R. H., Hansen, K. J. (2007). Branch renal artery repair with cold perfusion protection. *Journal of Vascular Surgery*, 46(3), 405-412.
- Hirose, T., Sawabata, N., Abe, T., Hayata, Y., Hiraga, S., Nishikawa, H., Taniguchi, S. (2020). Protective Effects of Cold Ringer's Solution Perfusion in Abdominal Aortic Surgery Requiring Renal Artery Clamp. *in vivo*, 34(2), 739-744.
- Tshomba, Y., Kahlberg, A., Melissano, G., Coppi, G., Marone, E., Ferrari,
 D., Chiesa, R. (2014). Comparison of renal perfusion solutions during
 thoracoabdominal aortic aneurysm repair. Journal of Vascular
 Surgery, 59(3), 623-633.

